

Asian Journal of Biochemistry, Genetics and Molecular Biology

Volume 13, Issue 2, Page 47-57, 2023; Article no.AJBGMB.98039 ISSN: 2582-3698

Fertility Evaluation of Adult Female Wistar Rats Administered with Ethanolic Extract of Pausinystalia yohimbe Stem Bark

Felicia N. Okwakpam^{a*}, Miebaka B. Otobo^b, Felix U. Igwe^a and A. Iyo^a

 ^a Department of Biochemistry, Faculty of Science, Rivers State University, Nkpolu-Oroworukwo, Port Harcourt, Rivers State, Nigeria.
^b Department of Biochemistry, Faculty of Science, University of Port Harcourt, Choba, Rivers State, Nigeria.

Authors' contributions

This work was carried out in collaboration among all authors. All authors read and approved the final manuscript.

Article Information

DOI: 10.9734/AJBGMB/2023/v13i2292

Open Peer Review History:

This journal follows the Advanced Open Peer Review policy. Identity of the Reviewers, Editor(s) and additional Reviewers, peer review comments, different versions of the manuscript, comments of the editors, etc are available here: https://www.sdiarticle5.com/review-history/98039

Original Research Article

Received: 21/01/2023 Accepted: 23/03/2023 Published: 30/03/2023

ABSTRACT

Pausinystalia yohimbe (P. yohimbe) stem bark powder is commonly used as seasoning for barbecue beef in Nigeria and some West African countries. This study evaluated the effect of ingesting ethanol extract of *P. yohimbe* stem bark on some hormones and tissues linked with fertility in female Wistar rats. A total of fifteen adult female Wistar rats weighing between 140 - 160g were used for this study after an initial Acute Toxicity test was done to establish a safe dose range of the extract. The animals were randomly divided into three groups of five rats per group. Group 1 served as control and received normal saline while Groups 2 and 3 received 400 mg/kg and 800

Asian J. Biochem. Gen. Mol. Biol., vol. 13, no. 2, pp. 47-57, 2023

^{*}Corresponding author: E-mail: okwakpam.felicia@ust.edu.ng;

Okwakpam et al.; Asian J. Biochem. Gen. Mol. Biol., vol. 13, no. 2, pp. 47-57, 2023; Article no.AJBGMB.98039

mg/kg body weight (bw) of ethanol extract of *P. yohimbe* stem bark respectively, via oral gavage, for 21 days. At the end of the treatment period, the rats were weighed, sacrificed and blood, ovary and uterus samples collected for determination of reproductive hormones (follicle-stimulating hormone, estrogen, and progesterone) and histological examination using standard methods. The results showed that LD_{50} of the ethanol extract for the female Wistar rats was 3807.89 mg/kg bw. There were significant (p<0.05) increases in body weight, estrogen and follicle-stimulating hormone (FSH) of the treated groups compared with the control. Histological examination also showed degenerative changes in the uterus of the rats in groups 2 and 3, with no alterations in the ovary when compared to control. These results suggest that continuous consumption of ethanol extract of *P. yohimbe* stem bark may alter the systemic concentration of estrogen and follicle-stimulating hormone as well as morphology of the uterus which may lead to reduced reproductive function and female infertility.

Keywords: Pausinystalia yohimbe; reproductive hormones; fertility; uterus and ovary.

1. INTRODUCTION

"Fertility is a significant aspect of human life that is not just a perception associated with miracle and mystery but has direct conceivable effect on reproduction and the future" [1]. "Though the present population growth rate is increasing on daily basis, it is projected that about 78 million people every year have reproductive issues relating to infertility, thus contributing significantly to global health problem worldwide" [1]. "Earlier a World Bank study had discovered that poor reproductive health is the main cause of death and incapacity, especially among women of 15 - 49 years in developing countries" [2].

"The normal physiological principle guiding female reproductive efficiency involves interplay between the hypothalamus that secretes gonadotropin-releasing hormone (GnRH) in a pulsatile manner and the pituitary gland which is stimulated by the hypothalamus via the hypothalamic-pituitary-adrenal axis to regularly control the secretion of luteinizing hormone (LH) and follicle-stimulating hormone (FSH). In addition, the ovary has both methodical enzymatic system and steroidogenesis for producing sex steroid hormones such as estrogen and progesterone alongside а functional uterus that responds to these hormones" [3].

"There is increasing use of plant-based spices and herbs in developing countries due to the beneficial effects of plants and herbal preparations" [4-10]. *"Pausinystalia yohimbe (P. yohimbe),* whose stem bark is commonly used as seasoning and added to barbecue meat ("suya") in Nigeria, is a common evergreen tree that belongs to the family of Rubiacease. This plant is known to be found amongst the South, West, and Central African Region in the main forest and jungle of Cameroun, Nigeria, Gabon, and Equatorial Guinea" [11]. The plant is also known as "Burantashi" amongst the local people of Northern Nigeria.

P. yohimbe contain yohimbine, an alkaloid that has been widely used for sexual erectile dysfunctions. Ojatula [12] reported that "P. yohimbe exhibited remarkable increase in sexual orientation, libido, and spermatogenic activity which are some of the indices that determine the ability of a male to produce viable spermatozoa. Its antifertility effect on male animals has also been extensively evaluated by other workers". Ogwo et al. [13] reported that "prolonged use of P. yohimbe caused deleterious effects on the testes, accessory glands, sperm motility, and sperm concentration which can lead to male infertility". Louis et al. [14] also reported that "as P. yohimbe improves erectile dysfunction, its continuous use may lead to reproductive tissue destruction, low sperm counts, and poor sperm motility". Lei et al. [15] also examined the severe acute intoxication with yohimbine in four simultaneous poisoning cases and concluded that yohimbine could cause deleterious effects on reproductive organs and hematological parameters on consumption. It has also been reported that *P. yohimbe* is traditionally used as a spice and for the treatment of exhaustion, chest pain, skin disorder, and inflammation [11,16].

Despite these findings, there is paucity of reports of its effect on fertility indices in females. Consequently, this study evaluated the effects of ethanol extract of *P. yohimbe* stem bark on some sex hormones and tissues linked with fertility in female Wistar rats.

2. MATERIALS AND METHODS

2.1 Collection and Identification of Plant Materials

The *P. yohimbe* stem bark was obtained from local herb dealers in Lafia, Nasarawa State, Nigeria and brought to the Biochemistry Research Laboratory of the Department of Biochemistry, Rivers State University. The plant material was taxonomically identified and authenticated at the Department of Plant Science and Biotechnology, Rivers State University, Nkpolu-Oroworukwo, Port Harcourt, Nigeria. The stem bark was chopped into pieces and dried under shade for 14 days. The dried stem bark was crushed in a mortar and thereafter ground into powder using an electrically powered locally fabricated mill.

2.2 Preparation of Plant Extract

Two hundred and fifty grams of the powdered material was macerated in 1.5 liters of ethanol for 48 hours and was filtered to obtain the extract in solution as filtrate. The filtrate was thereafter concentrated and evaporated to dryness in a hot air oven at 40° C to obtain a dark green crude extract that weighed 38.0g, representing a percentage yield of 15.20%. The dried extract was thereafter preserved in the refrigerator until needed. When needed, the extract was dissolved in normal saline (0.90% NaCl) at a concentration of 1g/ml, and the different concentrations were prepared from the stock.

2.3 Acute Toxicity Evaluation

For the acute toxicity evaluation, the new Lorke's method used by Orieke et al. [17] was adopted with slight modification. Two stages were involved in the test. In the first stage, 9 Wistar rats were assigned to 3 groups (A, B and C) with 3 rats each and were treated with 10.0, 100.0, and 1000.0 mg/kg of the extract respectively. The animals were thereafter monitored for the manifestations of toxicity signs and deaths within 24 hours.

With zero mortality recorded, the study proceeded to the second stage before which also involved the use of 9 rats assigned to 3 groups (A, B and C) and administered with single oral doses of 1600.0, 2900.0 and 5000.0 mg/kg respectively. The rats were again monitored for toxicity signs and deaths within 24 hours. The highest dose (5000 mg/kg) used was repeated on another set of 3 rats to confirm the earlier observations.

Acute toxicity values were calculated using Lorke's formula:

$$LD_{50} = \sqrt{A \times B}$$

Where;

A = Maximum dose that produced no mortality and

B = Minimum dose that killed all animals in a group.

2.4 Experimental Animals

A total of 15 adult female Wistar rats weighing 140 -160 g, obtained from the animal house of the Department of Pharmacology, College of Medical Sciences, Rivers State University, Nkpolu-Oroworukwo, Port Harcourt were used. The rats were assigned to 3 groups of five rats each in separate cages and allowed to acclimatize within a period of 14 days. They were housed under specific pathogen-free (SPF) conditions and were provided standard feed ("Vital feed, Nigeria") and water *ad libitum*, but starved for 12 hours before the commencement of the experiment.

2.5 Experimental Design

Groups 2 and 3 received repeated doses of the respective ethanolic extract of *P. yohimbe* stem bark via oral gavages once daily for 21 days. The doses of *P. yohimbe* stem bark ethanol extract given were extrapolated from the result of acute toxicity test.

Group	Identification	Treatment
Group 1	Normal Control	2 ml normal saline
Group 2	Experimental Group 1	400 mg/kg body weight (bw) of ethanolic extract of <i>P. yohimbe</i> stem bark
Group 2	Experimental Group 2	800 mg/kg bw of ethanolic extract of <i>P. yohimbe</i> stem bark

2.6 Biochemical Analysis

At the end of the 21 days of administration of the extract, the rats were weighed, sacrificed by cervical dislocation, and blood was collected using ocular puncture into plain bottles. The collected blood samples were allowed to clot and then centrifuged at 3000 rpm for 20 minutes using Table Centrifuge (Surgifield, SM80-2, England). The serum samples obtained were then transferred into clean sterile sample bottles and stored at 20°C until analyzed. The serum was used to assay for Follicle Stimulating Hormone (FSH), Estrogen, and Progesterone levels across the various groups using ELISA microplate (HIPO MPP-96, BIOSAN) following the protocol and procedure provided on the accubind kit from Biocode, Belgium.

2.7 Histological Examination

"The ovaries and uterus of the rats were excised, placed in sample holders containing 10% normal saline, and then taken to the laboratory for a histopathology examination using standard methods" [11].

2.8 Statistical Analysis

All data obtained were subjected to statistical analysis and values were expressed as mean \pm standard error of the mean (SEM). To determine whether there was a statistically significant difference among the experiment groups, the one-way analysis of variance (ANOVA) was used, followed by a post hoc Turkey test. A p-

value of less than 0.05 was considered statistically significant. All statistical analysis was performed using GraphPad Prism 9.1.0 software.

3. RESULTS

3.1 The Percentage Yield of Extract

Two hundred and fifty grams (250.0g) of the dry *P. yohimbe* stem bark powder yielded a dry solid extract that weighed 38.0 g representing a percentage yield of 15.20%. The extract was brown, sticky, and oily paste in consistency.

3.2 Acute Toxicity Study

No death was recorded in the first stage of the study following administration of 10, 100 and 1000 mg/kg bw oral doses of the extract to the female rats. All the rats retained their physical activities and showed no signs of toxicity (Table 1a). However, in the second phase of the study when 1600, 2900 and 5000 mg/kg bw of the extract were administered to separate sets of animals, mortalities were observed. While zero mortality was observed in groups 1 and 2 administered with 1600 and 2900 mg/kg bw. one hundred percent mortality was observed in Group 3 administered with 5000.0 mg/kg bw (Table 1b). A repeat of 5000.0 mg/kg bw oral dose on a separate set of 3 rats during the confirmatory test phase also produced 100% mortality. Using Lorke's formula, the Acute Toxicity (LD₅₀) value of the ethanol extract for the female Wistar rats was calculated to be 3807.89 mg/kg body weight.

Table 1a. Phase 1 acute toxicity evaluation of ethanolic extract of *P. yohimbe* stem bark

Group	Dose (mg/kg bw)	Mortality rate	Observation
1	10.0	0/3	Rats were active and physically
			balanced
2	100.0	0/3	Rats were active and physically
			balanced
3	1000.0	0/3	Rats were active and physically
			balanced

Table 1b. Phase 2 acute toxicity evaluation of ethanolic extract of *P. yohimbe* stem bark

Group	Dose (mg/kg bw)	Mortality rate	Observation
1	1600.0	0/3	Rats were active and physically
			balanced
2	2900.0	0/3	Rats were calm and physically
			inactive for a moment but regained
			physical activities within 24 hours.
3	5000.0	3/3	One hundred percent mortality
			recorded

 $LD_{50} = 3807.89 \text{ mg/kg body weight}$

3.3 Body Weight

Results of body weight changes following the administration of ethanolic extract of *P. yohimbe* stem bark is shown in Fig. 1. There was a significant (p<0.05) increase in the percentage body weight of the albino rats in group 2 and 3 which received 400 mg/kg and 800 mg/kg body weight of the extract respectively when compared with the control. However, this increase in body weight was not concentration dependent.

3.4 Serum Follicle Stimulating Hormone, Estrogen and Progesterone Level

The results of serum Follicle Stimulating Hormone (FSH) level following administration of *P. yohimbe* stem bark ethanol extract is shown in Fig. 2. There was a significant (p<0.05) higher serum FSH in Group 2 and 3 which received 400.0 mg/kg ad 800.0 mg/kg body weight extract respectively when compared with the control.

Fig. 3 shows the serum estrogen level of female Wister rats treated with ethanol extract. There

was significant higher (p<0.05) serum estrogen level in groups 2 and 3 that received 400 mg/kg and 800 mg/kg body weight of the extract respectively when compared with the control.

The result of the serum progesterone level after treatment with ethanolic extract of *P. yohimbe* stem bark is shown in Table 2. There was no significant (p<0.05) alteration in serum progesterone level among all the groups tested.

3.5 Effects of Ethanolic Extract of *P. yohimbe* Stem Bark on the Uterus and Ovary Histology

The photomicrographs of the uterus, showing sections in estrus of the cycle, of female Wistar rats administered with ethanolic extract of *P. yohimbe* stem bark are shown in Fig. 4. The uterus of treated rats (Fig. 4A2 and 4A3) showed extensive apoptosis of both luminal and glandular epithelia (green arrow) with marked infiltration of the connective tissue stroma by eosinophils. The epithelial lining is crowded and tall (white arrow).

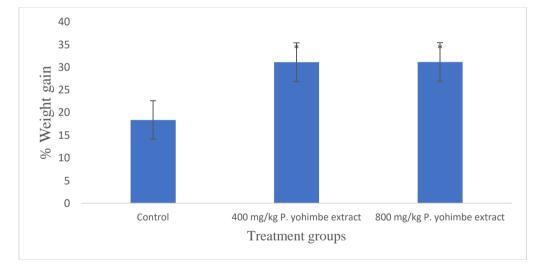

Fig. 1. Body weight of adult female albino rats treated with *P. yohimbe* stem bark

Values are expressed as Mean ± Standard error of mean (SEM). Bars with superscript* represents significant difference when the treatment groups are compared with control at p<0.05

Table 2. Serum progesterone levels in adult female Wistar rats treated with <i>P. yohimbe</i> stem
bark extract

Group	Treatment	Progesterone (ng/ml)
1	Control	8.56 ± 0.25
2	400 mg/kg body weight ethanolic extract of <i>P. yohimbe</i> stem bark	8.68 ± 0.07
3	800 mg/kg body weight ethanolic extract of <i>P. yohimbe</i> stem bark	8.39 ± 0.24
Values are	expressed as Mean + Standard error of mean (SEM) *1/alue is significant at p	0 05 when compared

Values are expressed as Mean ± Standard error of mean (SEM). *Value is significant at p<0.05 when compared to control

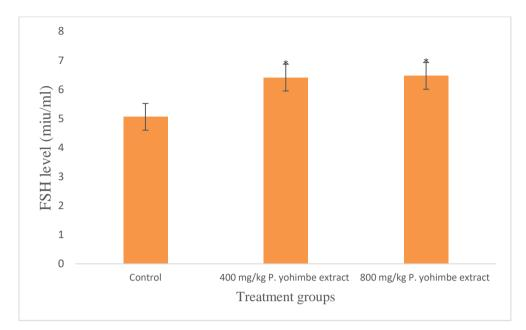

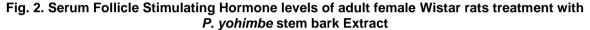

Values are expressed as Mean ± Standard error of mean (SEM). Bars bearing superscript* represents significant difference when the treated groups are compared with control at p<0.05

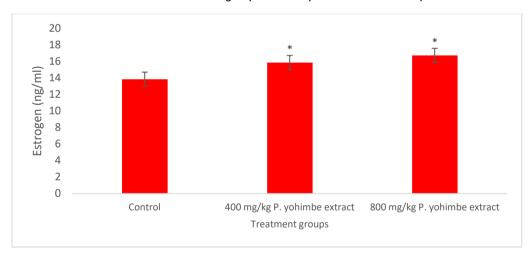

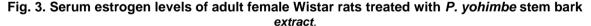

Values are expressed as Mean ± Standard error of mean (SEM). Bars bearing superscript* represents significant difference when the treated groups are compared with control at p<0.05

Fig. 5 shows the histomicrograph of the uterus of female Wistar rats exposed to ethanolic extract of *P. yohimbe* stem bark. All the sections of the ovary presented appear to be in the estrus or metestrus stage of their cycles and showed normal histomorphology.

4. DISCUSSION

The Acute Oral Toxicity value (LD_{50}) of ethanolic extract of *P. yohimbe* stem bark for the female

Wistar rats in this study was 3807.89 mg/kg body weight. This result is higher than that of Okolo and Egua [18] who reported the LD_{50} value of 2000.0mg/kg body weight for a methanolic extract of *P. yohimbe* stem bark in Wistar rats. Ijioma et al. [11] also reported a lower LD_{50} of 1050.0 mg/kg in mice. The difference in LD_{50} may be attributable to variations in the animal species used for the study [19], or the extraction solvent, route of administration, and inter-laboratory variations

[20]. The result obtained from this present study indicates a relatively higher margin of safety for the ethanolic extract of *P. yohimbe* stem bark.

Clarke and Clarke [21] had earlier reported that oral acute toxicity of a substance above 1000.0 mg/kg is relatively safe. Also, the extract was well tolerated at low to moderate doses and toxic only at a very high dose of 5000.0 mg/kg body weight where it recorded one hundred percent mortality. This conclusion agrees with the OECD guideline for acute toxicity studies. OECD [22] stated that "death is the expected endpoint of acute toxicity, and the absence of death within a population treated with a dose range at which death is expected indicates tolerance or lack of acute toxicity". The toxicity of this P. vohimbe stem bark alcohol extract at a higher dose as obtained in this study may be attributed to its unique phytochemical Although further compositions. work is required to properly reveal the nature and mechanism of action of these phytochemicals [23]. Studies have shown that the main alkaloid in P. yohimbe stem bark extract is yohimbine which is implicated as a major cause of toxicity [24].

There was a significant (p<0.05) increase in body weight (Fig. 1) and serum estrogen (Fig. 3) of the rats in the groups treated with graded doses of the extract. Increased estrogen level promotes the storage of fat for healthy reproductive years which leads to weight gain [25]. The results obtained in this study agree with this assertion.

Administration of the ethanolic extract of P. vohimbe stem bark for 21 days significantly (p<0.05) increased the level of serum Follicle Stimulating Hormone (FSH) and serum estrogen (Figs. 2 and 3) with no significant (p>0.05) alteration in the serum level of progesterone in all test groups when compared with the control group (Table 2). This result agrees with the work of Ajonuma et al. [26], who reported an increase in FSH levels in adult female Sprague Dawley (SD) rats that received 300.0mg/kg body weights of aqueous extracts of P. vohimbe for 6 weeks when compared to the control. Our results suggest that the ethanolic extract of P. vohimbe stem bark may stimulate the secretion of FSH by affecting the hypothalamic/pituitary axis. However, the results do not have dosedependent effects on progesterone, a critical reproductive hormone, in adult female Wistar rats.

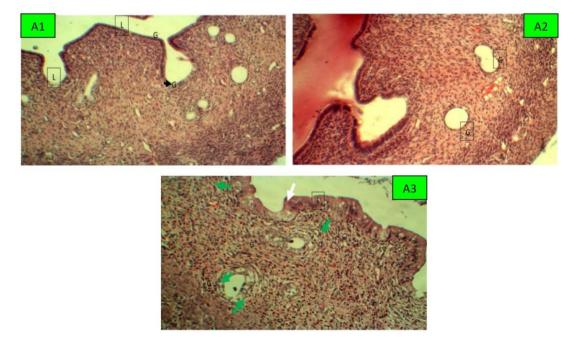

Fig. 4. (A1 – A3) Photomicrograph of the uterus of female Wistar rats

A1: Group 1 (Control); A2: Group 2 animals treated with 400.0mg/kg ethanolic extract of P. yohimbe stem bark;
A3: Group 3 animals treated with 800.0 mg/kg ethanolic extract of P. yohimbe stem bark. The epithelial lining of the lumina and glands are low columnar and distinct cells (Black arrow), Lumen (L); endometrial glands (G).
Magnification: H&E x200

Okwakpam et al.; Asian J. Biochem. Gen. Mol. Biol., vol. 13, no. 2, pp. 47-57, 2023; Article no.AJBGMB.98039

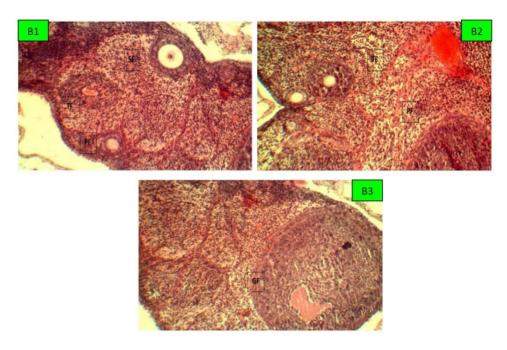

Fig. 5. (B1 – B3) Photomicrograph of the ovary of female Wistar rats

B1: Group 1 (Control); B2: Group 2 animals treated with 400.0mg/kg ethanolic extract of P. yohimbe stem bark; Group 3 animals treated with 800.0 mg/kg ethanolic extract of P. yohimbe stem bark. Primordial follicle (PF); Secondary follicle (SF); Tertiary follicle (TF); Graafian follicle (GF); Magnification: H&E x200

The increasing serum estrogen levels observed following the administration of ethanolic extract of P. yohimbe stem bark in the female Wistar rats may be due to induced de novo estrogen synthesis and/or the presence of some phytoestrogens in the extract. According to Amah-Tariah et al. [27] "phytoestrogens are plant-derived natural compounds similar to estrogens in terms of structural and functional performance and therefore have estrogenic effects". "This estrogenic property either activates the estrogen receptors or increases estrogen synthesis by improving FSH concentrations" [25,28]. "Phytoestrogens have been reported to influence the hypothalamicpituitary-gonadal axis as well as the external genitalia" [27]. "Ingestion of phytoestrogens in plants may also have some stimulatory role in the release of enzymes such as aromatase, and 17-α hydroxylase which are necessary for estrogen production, thus, increasing the secretion of gonadotropins (FSH), and release of estrogens" [27].

There was no significant (p>0.05) alteration in progesterone levels in the tested groups compared to the control (Table 2). This result agrees with Ajonuma et al. [26] who also reported that "there was no significant difference in progesterone level in adult female Sprague Dawley (SD) rats that received 300.0 mg/kg body weights of aqueous extracts of *P. yohimbe* for 6 weeks when compared to the control". This suggests that progesterone does not act as an anti-estrogen in this situation and that this hormone, particularly in low doses, may have a stimulating influence in facilitating an effect on the hypothalamic-pituitary system. Reproductive systems are regulated by hormones, and hormonal disorders such as inadequate or excessive production of certain hormones are the most common causes of infertility.

The result of histological examination shows remarkable alteration in tissue morphology of the uterus in treated rats compared to control. The uteri of the treated groups were in the late metestrus stage of their cycle and the epithelial lining of the Lumina and glands are low columnar and distinct cells. This revealed an alteration in the duration of the phases of the estrous cycle in treatment groups when compared with that of the control.

"Endometrial hyperplasia is a state of excessive proliferation of the cells of the endometrium or inner lining of the uterus" [29]. "Most cases of endometrial hyperplasia are a consequence of high levels of estrogens, combined with insufficient levels of the progesterone-like hormones which ordinarily counteract estrogens' proliferative effects on this tissue" [3,30]. "Endometrial hyperplasia is a major risk factor for the progress or even co-existence of endometrial cancer" [31,32]. "Estrogen stimulates the uterus thereby changing the uterine milieu and creating non-receptive conditions" [33,34].

There was no observable pathologic change in the ovary histology of all test groups; the ovary showed normal cortical stroma containing ovarian follicles in various stages of development. The observed ovaries appear to be in the estrus or metestrus stage of their cycles.

Continuous ingestion of ethanolic extract of *P. yohimbe* stem bark could ultimately result in alterations in the functional integrity of the uterine cycle as well as other hormone interaction and secretion. A similar result has been reported in female Sprague Dawley rats [26] and in male albino rats [13-15]. Further investigation is required to ascertain the duration of the phases of the estrous cycle and the number of matured follicles in the ovary of treated groups.

5. CONCLUSION

P. yohimbe stem bark powder, commonly known as "Burantashi", has been used as a spice for barbecue beef and sexual stimulant. The result of this study shows that chronic ingestion of ethanolic extract of P. yohimbe stems bark by female Wistar rats significantly increased serum estrogen and follicle stimulating hormone levels as well as body weight. However, serum progesterone levels were not significantly altered. Histological examination of the uterus also revealed extensive apoptosis of both luminal and glandular epithelia with marked infiltration of the connective tissue stroma by eosinophils in the treated groups compared to the control. Histology of the ovaries showed intact cells with normal histomorphology and no significant alterations.

Chronic consumption of *P. yohimbe* stem bark powder by females could result in hormonal imbalance, impairment of the internal reproductive organ function and infertility. Hence, careful use of such herb should be encouraged especially when managing couples with reproductive challenges.

ETHICAL APPROVAL

All animal experiments in this study were carried out in compliance with guidelines for the Care and Use of Laboratory Animals [18], as well as the U.K Animals (Scientific Procedure) Act, 1986 and associated guidelines including EU Directives 2010/63/EU for animal experiments. Also, ethical approval for use of animals for experiments was sought and obtained from the Ethical Committee of Rivers State University, Nkpolu-Oroworukwo, Port Harcourt, Nigeria.

COMPETING INTERESTS

Authors have declared that no competing interests exist.

REFERENCES

- 1. Nwogueze BC, Ojieh AE, Ossai RN, Eke CN, Ufearo CS. Reproductive function evaluation in female wistar rats treated with aqueous leaf extract of *Cissus Aralioides*. Bioscience Biotechnology Research Asia. 2019;16(4):1-7.
- 2. Otuba JA, Aisen OA. Sexual problems in Women counseled for Sterilization. Chinachei Publishers. 1989;13-40.
- 3. Richard J, Stephanie A, Pangas. The ovary: Basic biology and Clinical Implications. The Journal of Clinical Investigation. 2010;120(4):963-982.
- Ulbricht C, Costa D, Rusie S, Weissner W, Woody J. Clinical evidence of herb-drug interaction: A systematic review by the natural standard research collaboration. Current Drug Metabolism. 2008;9(10): 1063-1120.
- Omeodu SI, Aleme B, Uahomo PO, Osah PC. Effect of *Decryodes edulis* (African Black Pear) aqueous leaf extract on Liver enzyme markers of acetaminopheninduced hepatotoxicity in Wistar Rats. Asian Journal of Biochemistry, Genetics and Molecular Biology. 2022;1(2):48-56.
- Akoko S, Aleme BM, Uahomo PO. The effect of addition of extracts of Vernonia amygdalina and Moringa oleifera in the nutrition of alloxan-induced diabetic Wistar Rats. International Journal of Pharma Research and Health Sciences. 2022; 10(4):3455-3462. DOI:https://doi.org/10.21276/ijprhs.2022.0

4.04

 Aleme BM, Omeodu SI, Akoko S, and Uahomo PO. Alloxan-Induced Diabetes: The synergistic effects of combined ethanolic leaf extract of *Dacryodes edulis* and *Psidium guajava*. International Journal of Pharmaceutical Research and Applications. 2022;7(4):1705-1710.

- Omeodu SI, Uahomo PO, Porobe VL. Antidiabetic and hepatoprotective effects of combined aqueous leaf extract of *Azadirachta indica* and *Mangifera indica* in alloxan monohydrate-induced diabetic Wistar Rats. EPRA International Journal of Multidisciplinary Research. 2022;8(10): 249-256.
- 9. Uahomo PO, Isirima JC, Akoko S. Evaluation of phytochemicals and bioactive properties in leaf and root parts of *Cyathula prostrata* (Pasture Weed) - A qualitative and quantitative analysis. Asian Plant Research Journal. 2022;9(3):8-16.
- 10. Omeodu SI, Uahomo PO. Antihyperglycemic and hepatoprotective properties of combined aqueous leaf extract of *Vernonia amygdalina* and *Moringa oleifera* in experimentally induced diabetic rat model. International Journal of Recent Research in Life Sciences. 2023; 10(1):1-7.
- 11. ljioma SN, Nwosu CO, Nwankwo AA. Comparative acute toxicitv and hypoglycaemic studies of five Nigerian indigenous medicinal plants namely: Acalypha wilkesiana, Pausinystalia yohimbe, Moringa oleifera, Loranthus micranthus and Telfairia occidentalis in experimentally induced hyperglycaemic rats. TLEP International Journal of Biotechnology, Agriculture and Environmental Research. 2015;1(2):1-8.
- 12. Ojatula A. Effect of *Pausriystalia yohinbe* methanol root extract on some cardiovascular and hematological variable in Wistar rats. International Journal of Progressive Science and Technologies. 2020;18(1):142-147.
- 13. Ogwo EU, Osim EE, Nwankwo A, Ijioma S. Semen quality in male albino rats fed with various concentrations of *Pausinystalia yohimbe* bark powder (*Burantashi*). Journal of Medical and Dental Science Research. 2016;3(1):16-24.
- 14. Louis CA, Adebisi SB, Samira MM. Adverse effects of prolonged used as *Pansinystalia yohimbe* on sperm and reproductive organs in rats. Fertility *and* sterility. Medical Journal Laboratory Science. 2007;108(3):314.
- Lei Z, Xmo H, Jun Z, Le D, Li L, Wenjing G. Severe acute Intoxication with yohimbine: Four Simultaneous Poision. Casesforensic Science International. 2021; 320(9):110-705.

- Asadu CO. Evaluation of immuodulator effect of *Pausinystalia yohimbe* methanol extract on sister rats. Journal of Medical Sciences. 2018;12(2):34-36.
- Orieke D, Ohaeri OC, Ijeh II, Ijioma SN. Identification of phytocomponents and acute toxicity evaluation of *Corchorus olitorius* leaf extract. European Journal of Medicinal Plants. 2018;23(1):1-16
- Okolo RU, Egua MO. A Preliminary Oral Toxicity Studies on *Pausinystalia Yohimbe* British Journal of Pharmacology and Toxicology. 2019;9(1):1-8.
- Elujoba AA, Odeleye OM, Ogunyemi CM. Traditional medicinaldevelopment for medical and dental health care delivery system in Africa. Afr. J. Tradit. Complement. Altern. Med. 2005;2:46-61.
- 20. Griffith JF. Inter-laboratory variations in the determination of acute oral LD50. Toxicol Appl Pharmacol. 1964;6:726–730.
- 21. Clarke EGC, Clarke ML. Veterinary toxicology. Bailliere Tindall; 1975.
- 22. OECD. Test No. 425: Acute Oral Toxicity: Up-and-Down Procedure, OECD Guidelines for the Testing of Chemicals, Section 4, OECD Publishing, Paris; 2022. Available:https://doi.org/10.1787/97892640 71049-en
- Brown, A. Hearth toxicity Related to Herbs & Dietary supplements: online table of case Report part 4 of 5. Journal of Dietary Supplements. 2018;15(4):516-555.
- 24. Ijioma SN, Osim EE, Nwankwo AA, Nwosu CO. Antioxidant potentials *and* effects on the hematology *and* osmotic fragility scores of a polyherbal formulation used in southeast Nigeria. Journal of Basic and Clinical Physiology and Pharmacology. 2019;20170099.
- Nguyen HT, Polimati H, Annam SSP, Okello E, Thai QM & Vu TY. Lobaric acid prevents the adverse effects of tetramethrin on the estrous cycle of female albino Wistar rats. PLoS ONE. 2022; 17(7):e0269983.
- Amah-Tariah FS, Nwafor CC, Ajah AA & Bekinbo MT. Changes in some female reproductive parameters of Albino wistar rats by hydroethanol leaf extract of fleurya aestuans. International Journal of Reproduction, Contraception, Obstetrics and Gynecology. 2016;5:3806-3810.
- 27. Katherine E, Yin I, Perere L, Korach K. Characterization of estrogenic and androgenic activities for bisphenol A-lik

Chemical: In transcriptional activation. Toxicological Science. 2019;172(1):23-37.

- Ajonuma LC , Bamiro AS, Salau L, Umore GA, Okoye II, Makanjuola SL. *Pausinylstalia yohimbe* affects reproductive hormones, estrus cycle and folliculogenesis in adult female rats. Journal of Medicine, Physiology and Biophysics. 2018;44:1-8.
- Mats B, Liza J, Han B, Nicks K, Dahm K, Ander E, Micheal O, Lars N. Livebirth after uterus transplantation, The Lancet. 2015; 385(9968):607-616.
- 30. Odigie BE, Odigie JO. Histophological examination of the visceral organs of albino wistar rats pre-exposed to *Ocimun gratissimum* crude Decoction. International Journal of Pharmaceutical Science Invention. 2014;5(3):33-35.

- 31. Lentz S Loggie B. Hyperthermic intraperitoneal chemotherapy in Ovarian cancer first report of the HPER-O registry, International Journal of Gnaecologic Cancer. 2010;20(1):6-7.
- Stewart E, Cookson C, Ruth A & Renate R. Epidemiology of uterian fibroids, a sysmatic review. An international Journal of Obstetrics and Gnaecology. 2017; 124(10):150-175.
- Blessing E, David RJ, Smead Y, Tsang A, Meskri P, Kimani KM, Richard C.Validation of digital pathology making for primary histopathological diagnosis. Histopathology. 2016;6(8): 1063-1072.
- 34. Jones HW. Reproductive impairment and malformed uterus. Journals Medical Science. 2021;2(1):45-51.

© 2023 Okwakpam et al.; This is an Open Access article distributed under the terms of the Creative Commons Attribution License (http://creativecommons.org/licenses/by/4.0), which permits unrestricted use, distribution, and reproduction in any medium, provided the original work is properly cited.

Peer-review history: The peer review history for this paper can be accessed here: https://www.sdiarticle5.com/review-history/98039